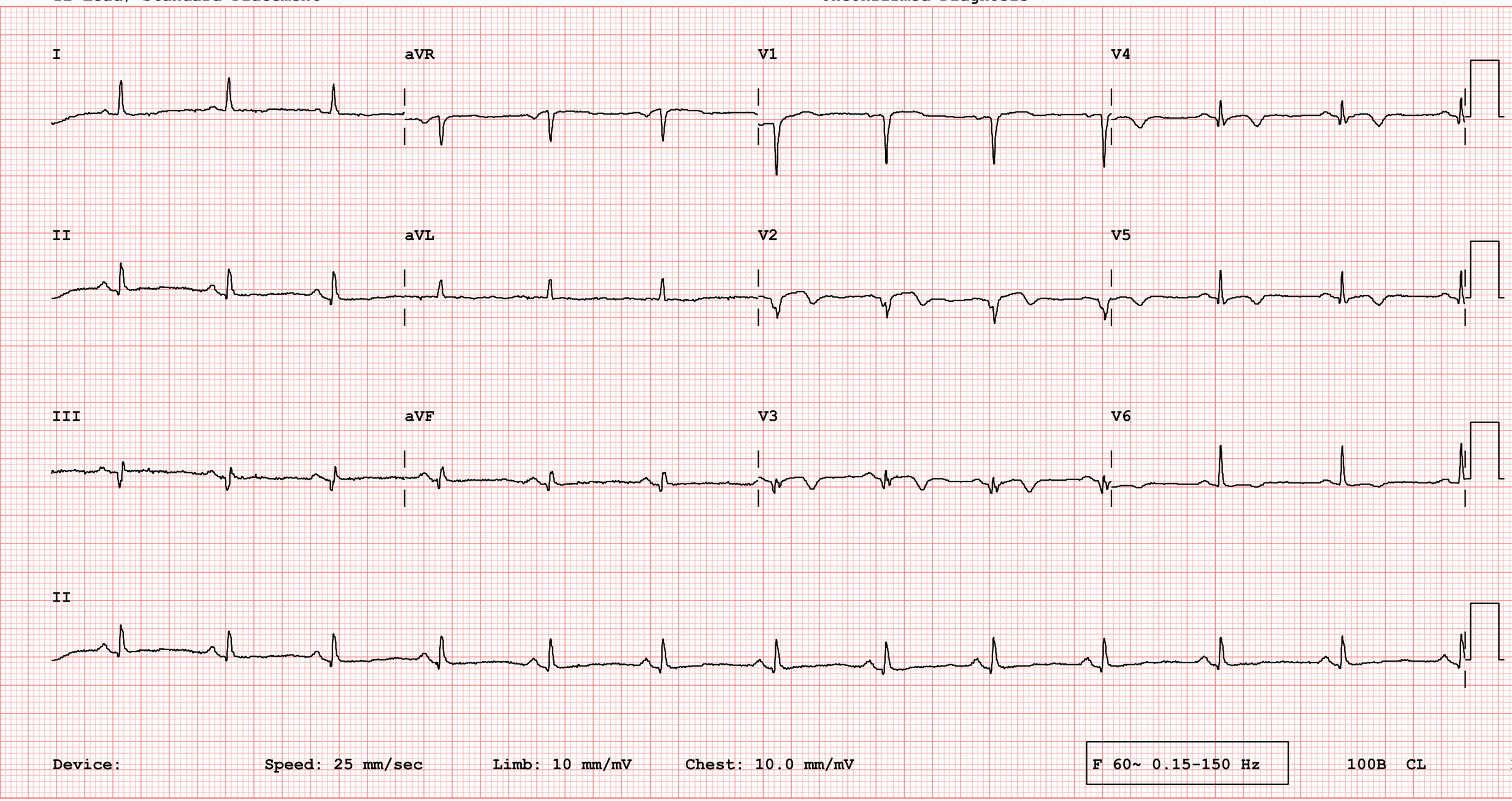
MALABANTI VIJAYKUMAR 12/07/2021 10:40:11

57 Years Male SRINIVASA HEART CENTRE,HNK,WGL.

Rate	76	. SINUS RHYTHM.....normal P axis, V-rate 50- 99
RR	789	. NONSPECIFIC INTRAVENTRICULAR CONDUCTION DELAY.....QRSd >115mS, not LBBB/RBBB
PR	136	. ANTEROSEPTAL INFARCT, AGE INDETERMINATE.....Q >35mS, T neg, V1-V2
QRSD	135	
QT	363	
QTcB	409	
QTcF	393	
--AXIS--		
P	65	
QRS	18	
T	73	

- ABNORMAL ECG -

12 Lead; Standard Placement Unconfirmed Diagnosis



Device: Speed: 25 mm/sec Limb: 10 mm/mV Chest: 10.0 mm/mV F 60~ 0.15-150 Hz 100B CL P?